

Case 3

63F

ACoA AN

(unruptured)

Case 3 63F

現病歴	閃輝暗点様症状の精査で近医脳神経外科クリニック受診。 MRIの結果incidentalにACoA Anを指摘され当科紹介。
既往歴	特記すべき事項なし
内服薬	定期内服薬なし
生活歴	特記すべき事項なし
現症	清明、見当識良好 特記すべき神経脱落症状なし

MRI/MRA



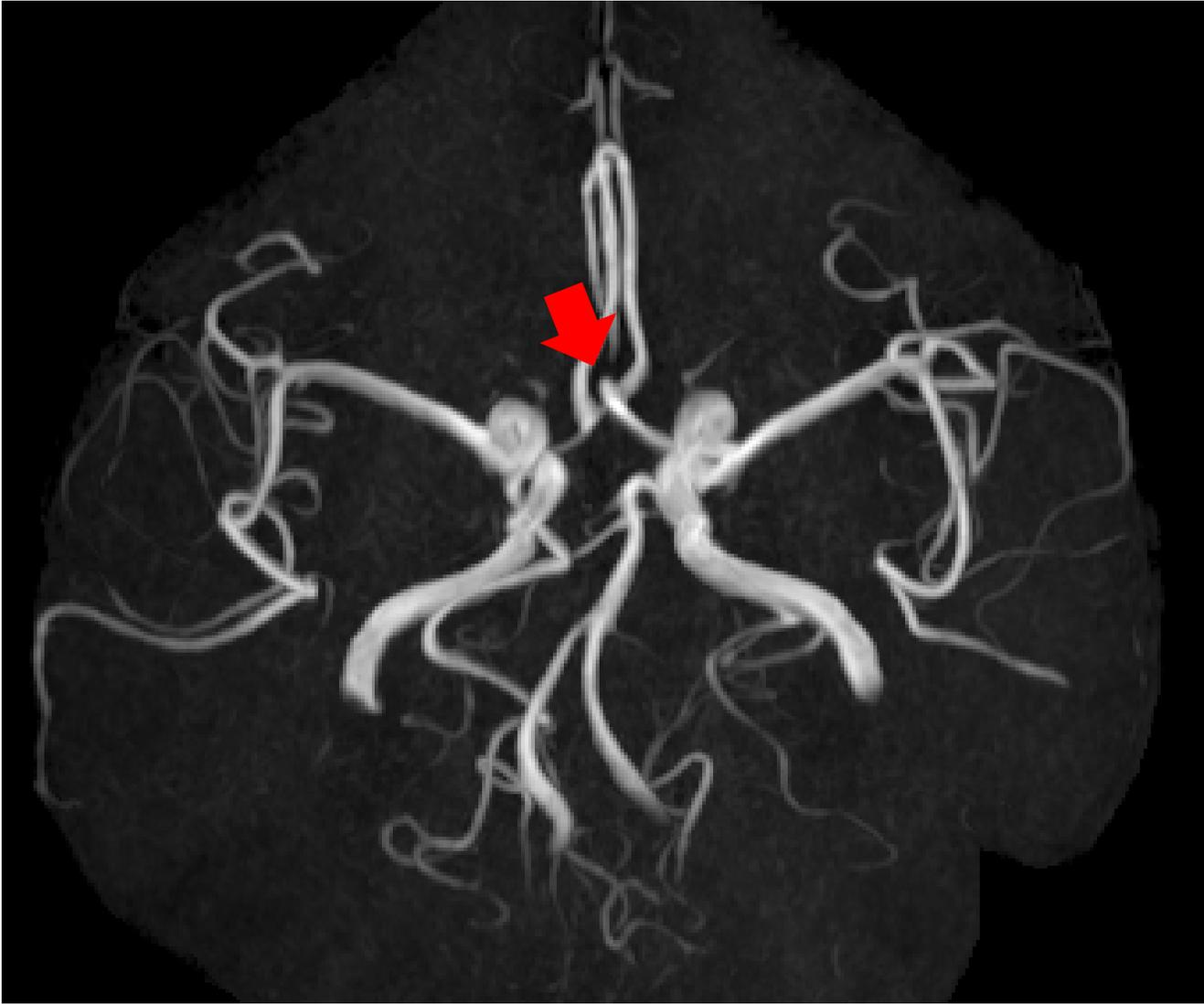

Lt A1 dominant



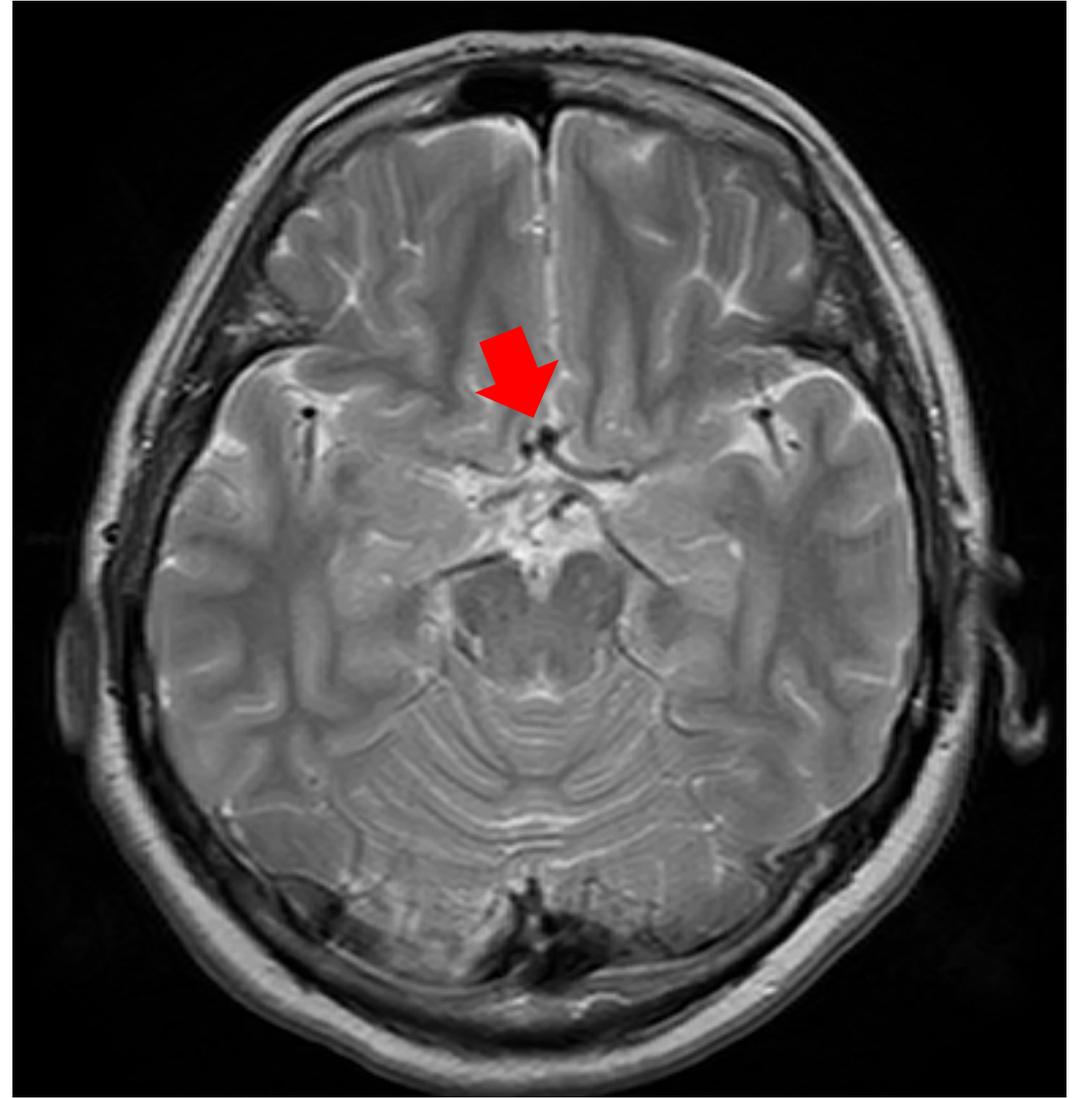

CTA



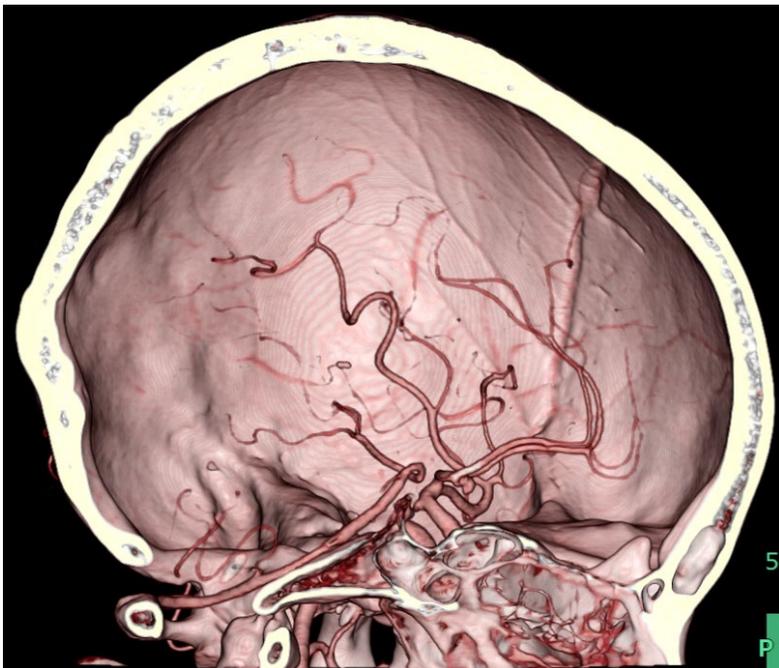

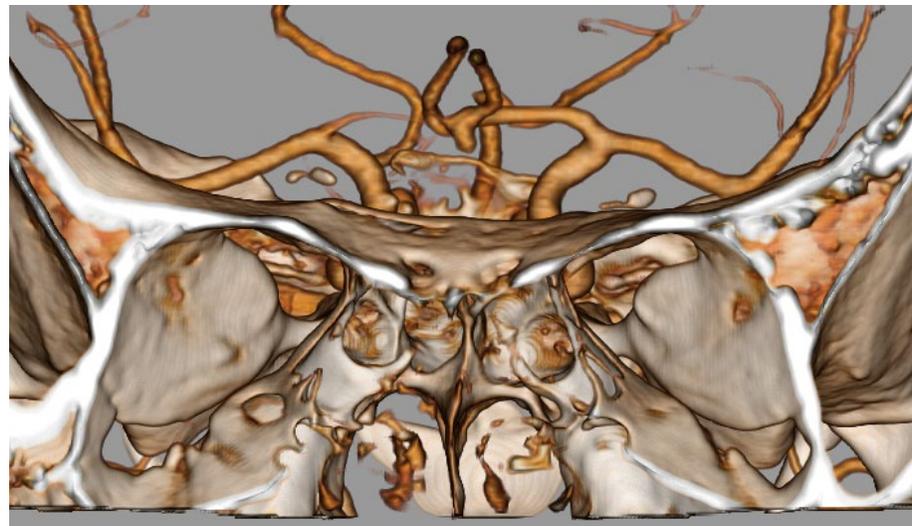

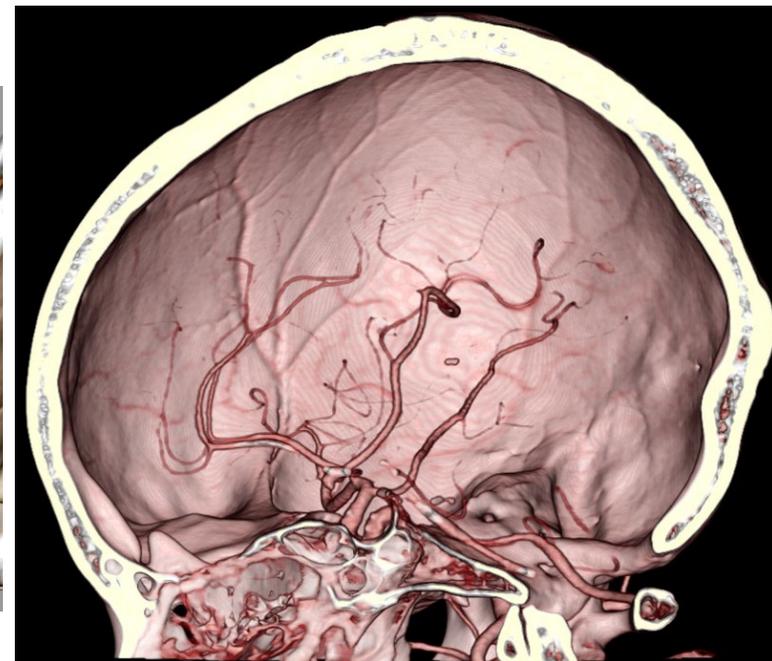

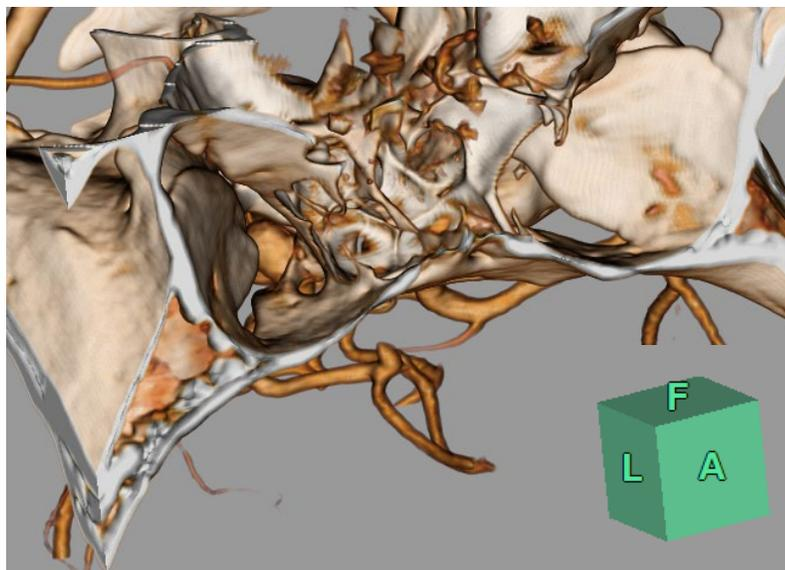

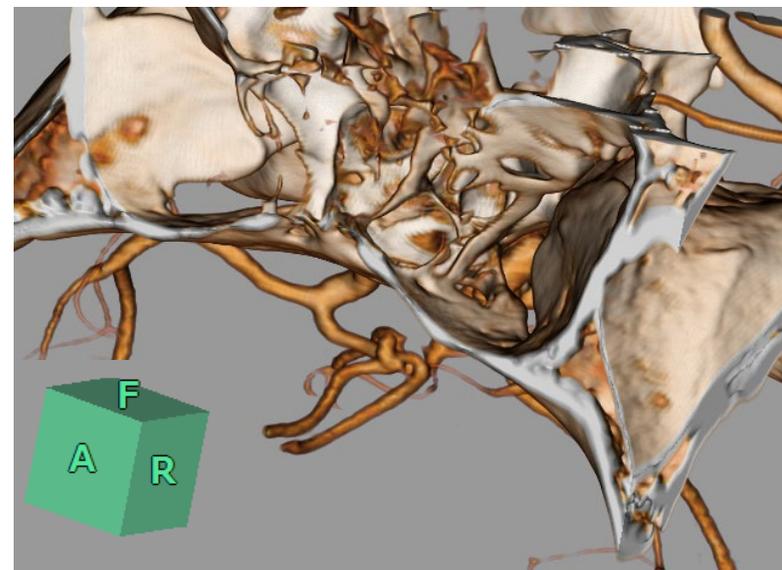

CTA



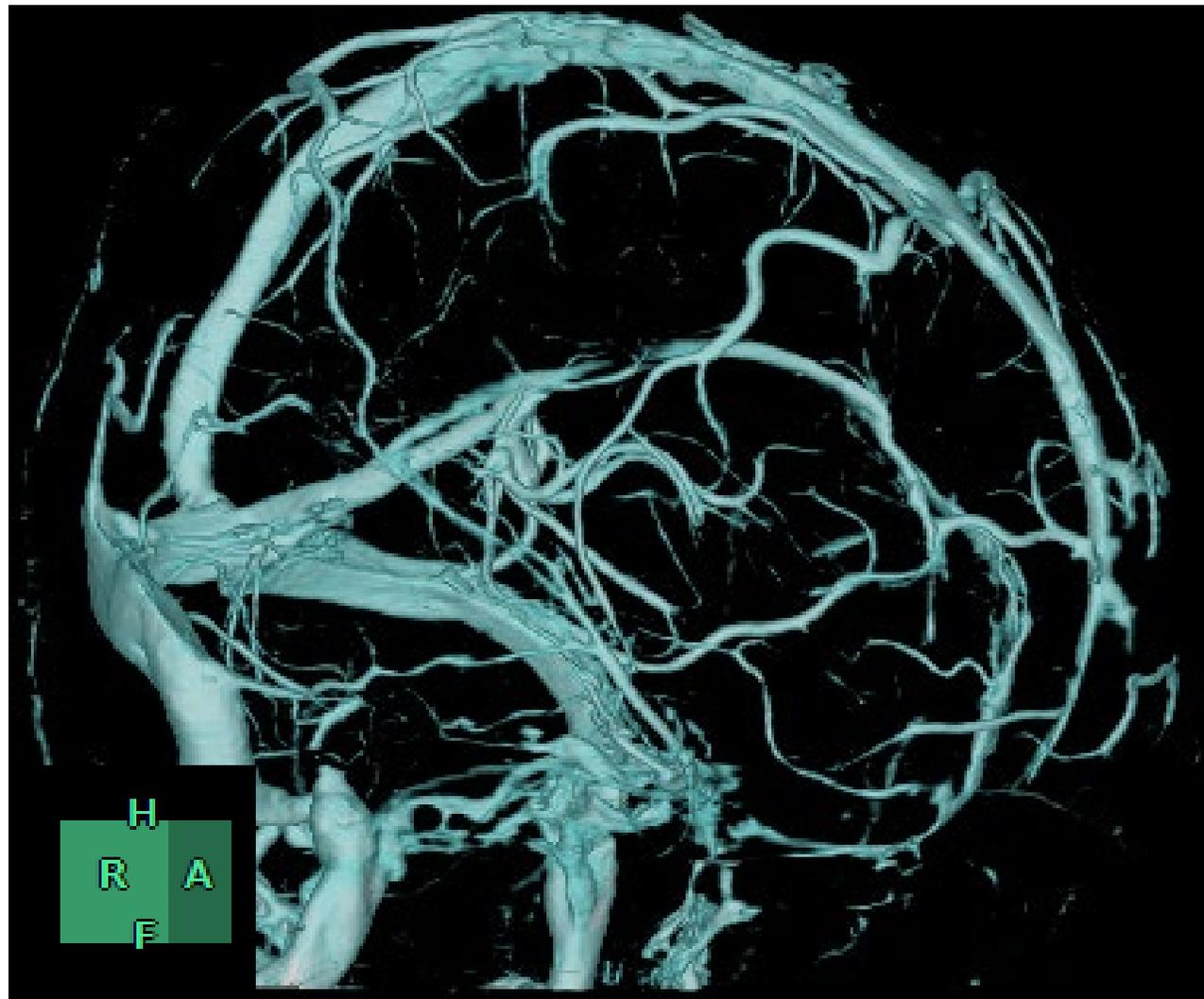

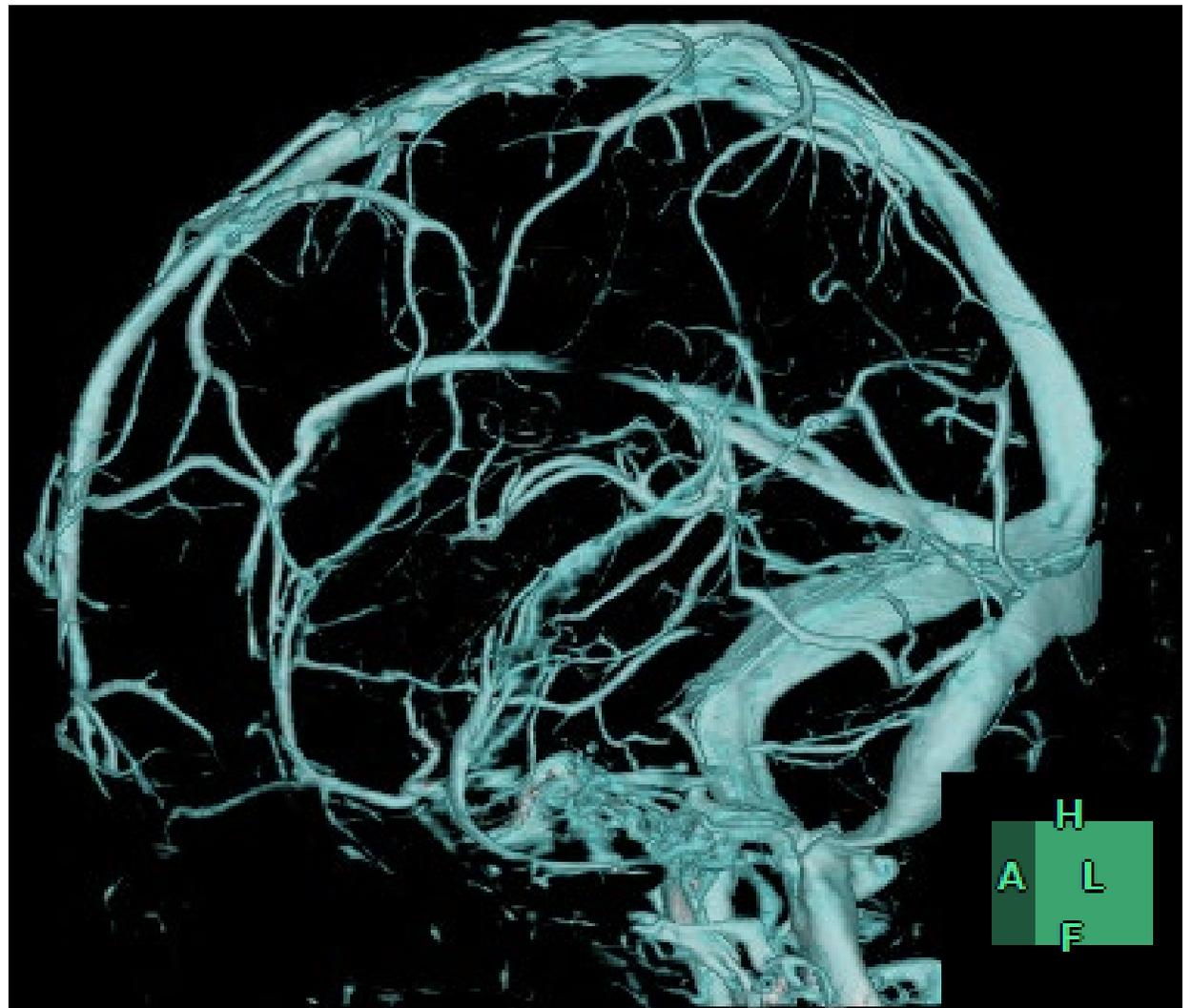

左内頸動脈撮影(右鼠径アプローチ)



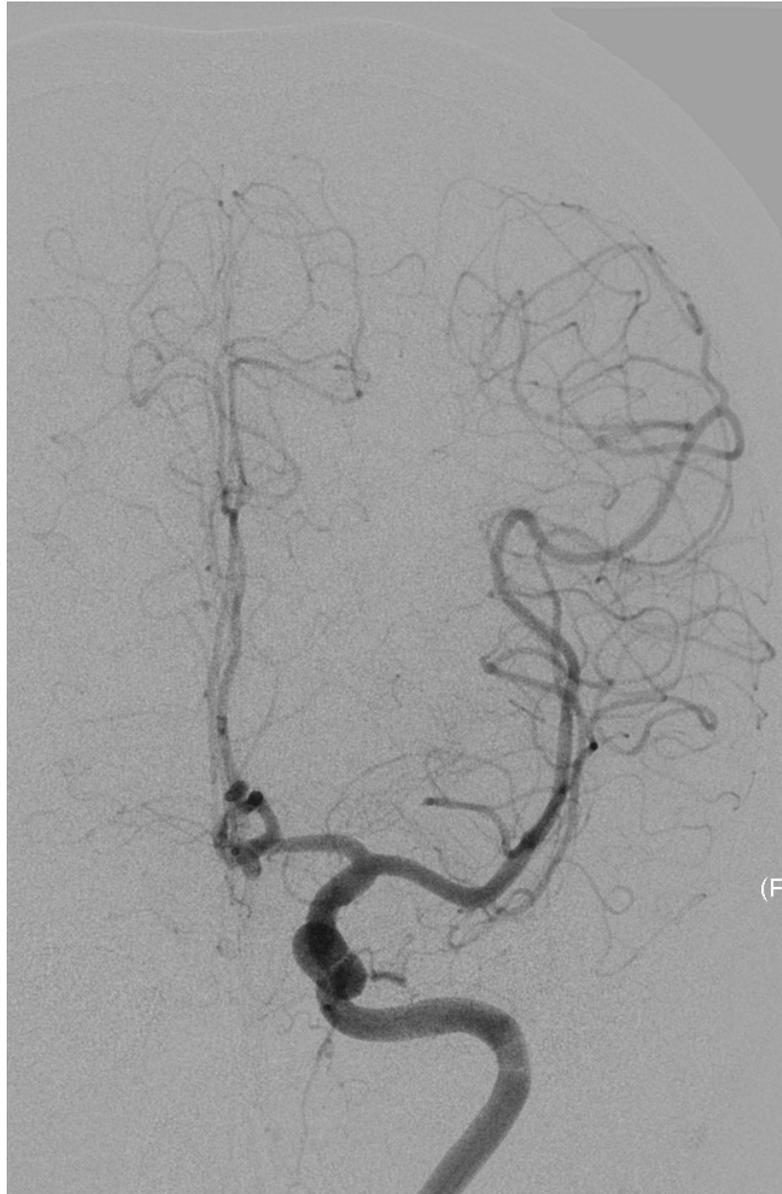

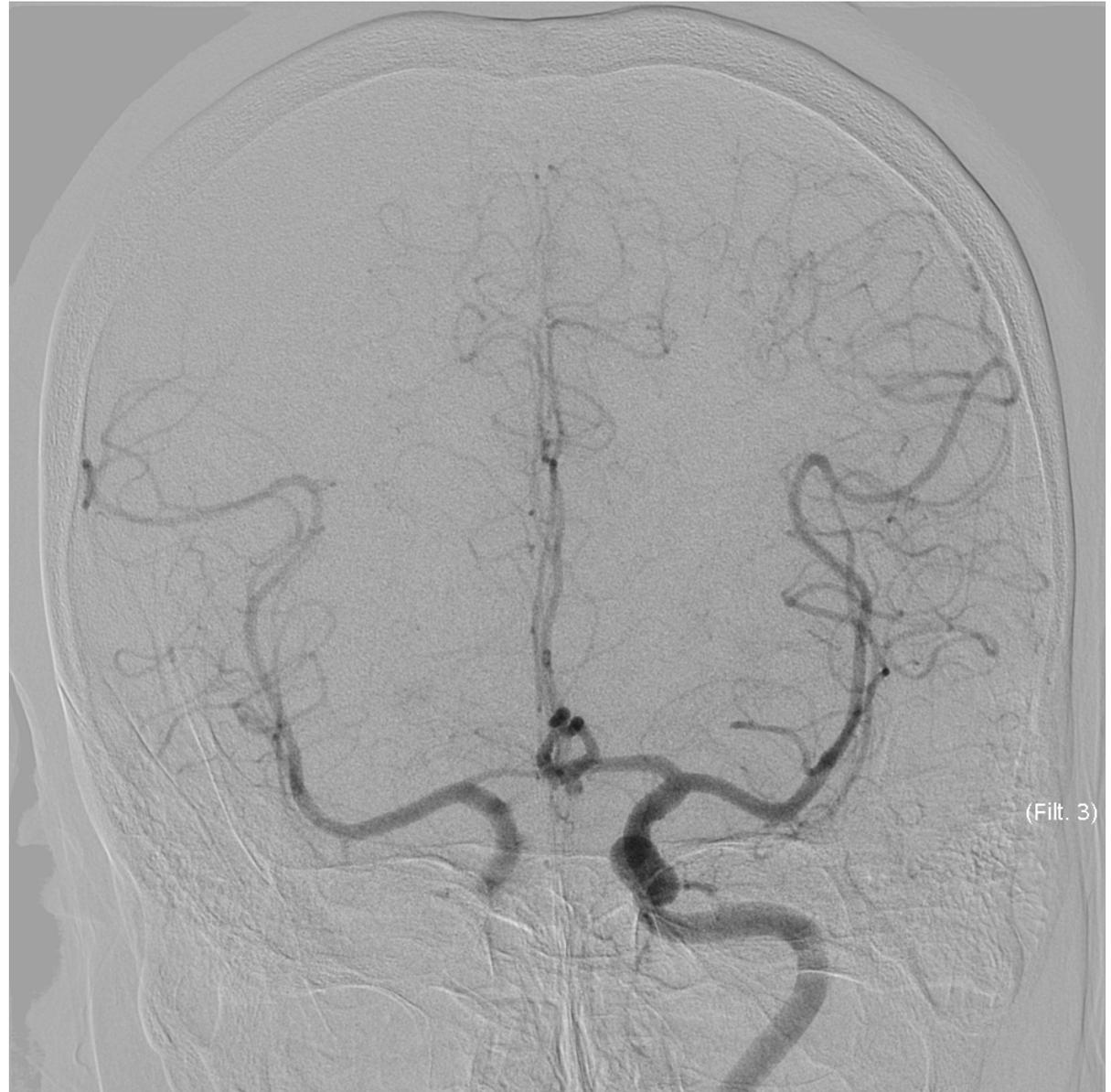

左內頸動脈攝影(3D-RA)



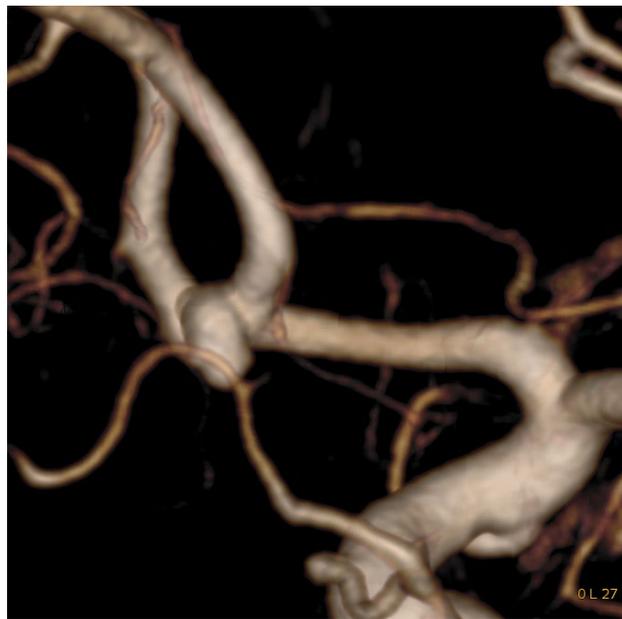

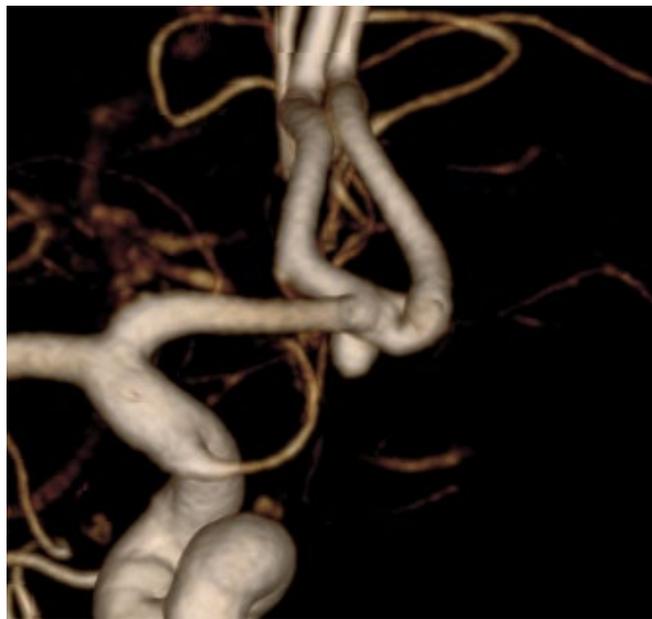

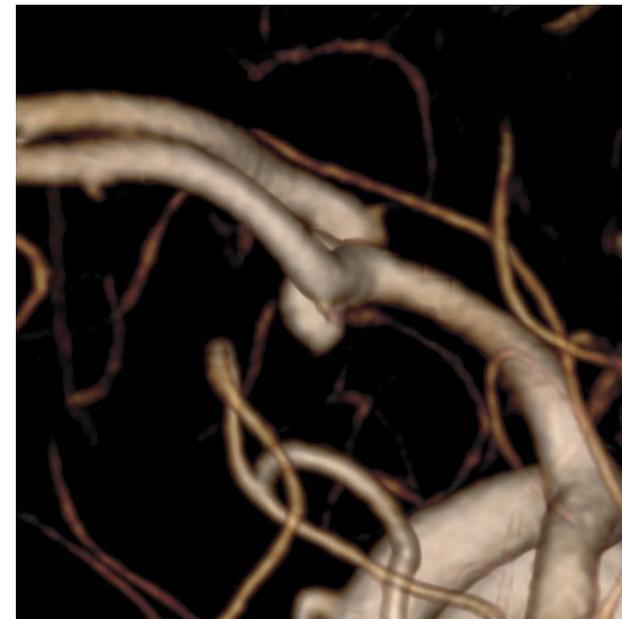

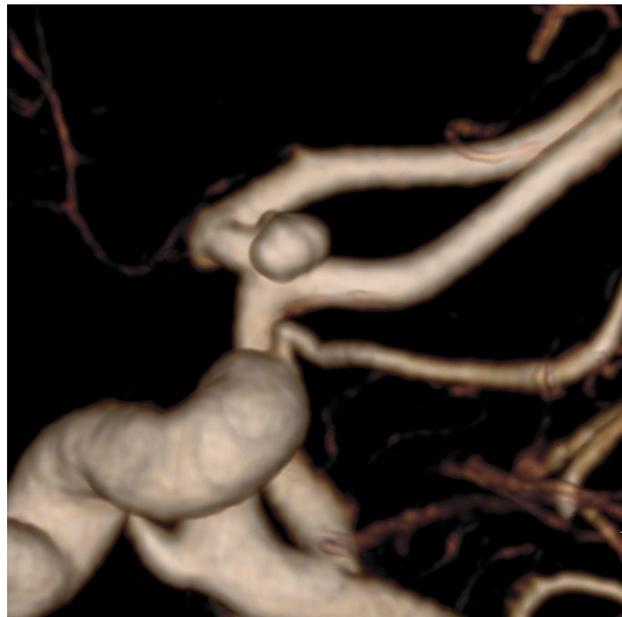

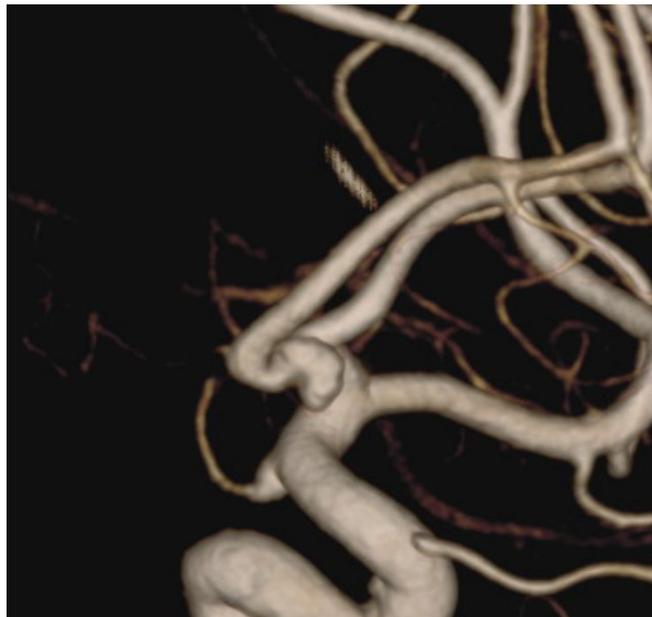

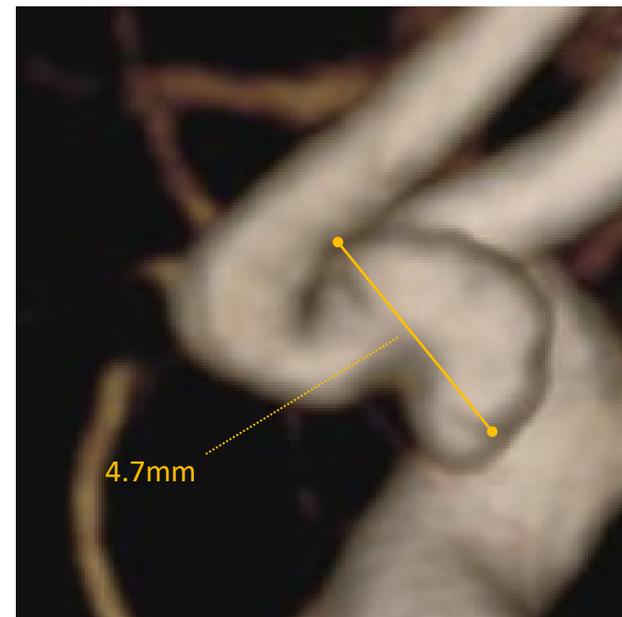

Case 3 summary

- ✓ 無症候性未破裂ACoA動脈瘤
- ✓ 最大径約5mm、neck近傍にbleb存在
- ✓ 両側A1開存(左優位)

To be discussed...

- ✓ 治療は？ 直達手術？ 血管内治療？
- ✓ 直達手術の場合のアプローチ法、clip application
- ✓ 血管内治療の場合
 - ①Double catheter ②Balloon assist ③Stent assist (single)
 - ④Stent assist (multiple) ⑤その他