Case 3

57M

**Lt. IC giant, partially thrombosed aneurysm
(unruptured, symptomatic.)**



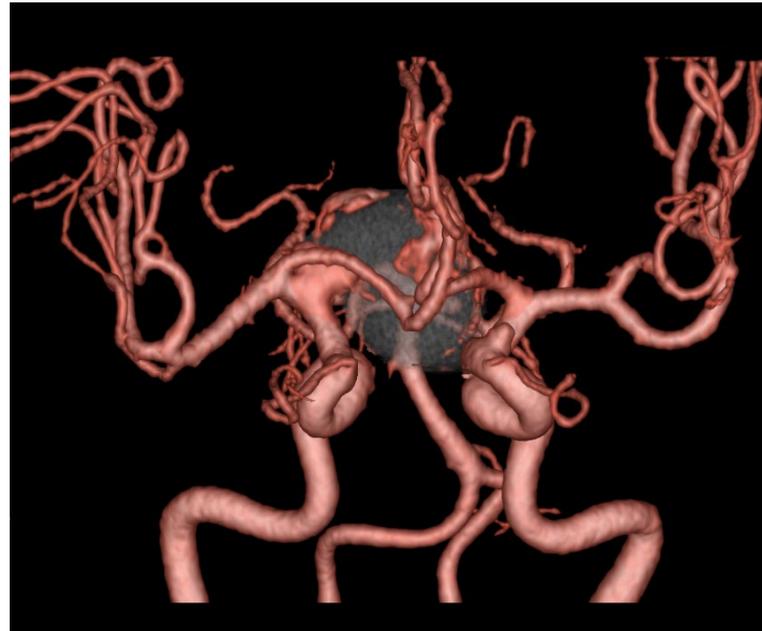

Case 3 57M

現病歴	1年前より進行性右視力低下 精査で右内頸動脈に巨大動脈瘤指摘。 精査加療のため紹介受診。
既往歴	特記すべき事項なし
内服薬	定期内服薬なし
生活歴	特記すべき事項なし
現症	右視力0.4↓（矯正） 両耳側視野欠損、両眼中心暗点拡大 眼位・眼球運動正常

MRI

T2WI

FLAIR



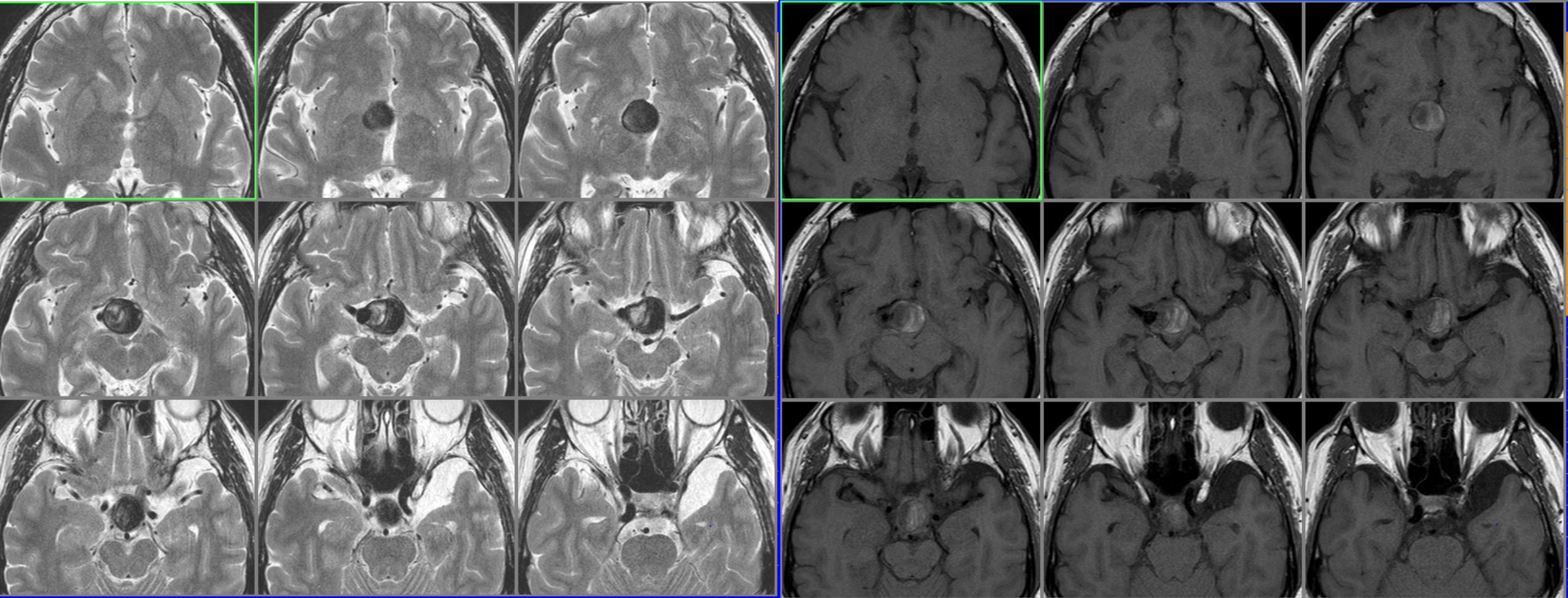

**MRI
FLAIR
(coronal)**

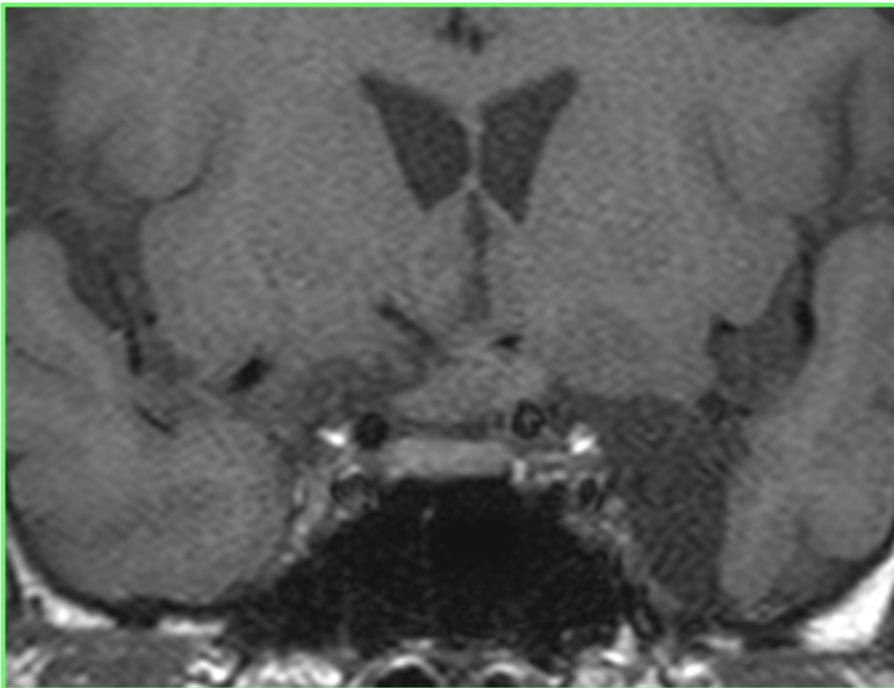

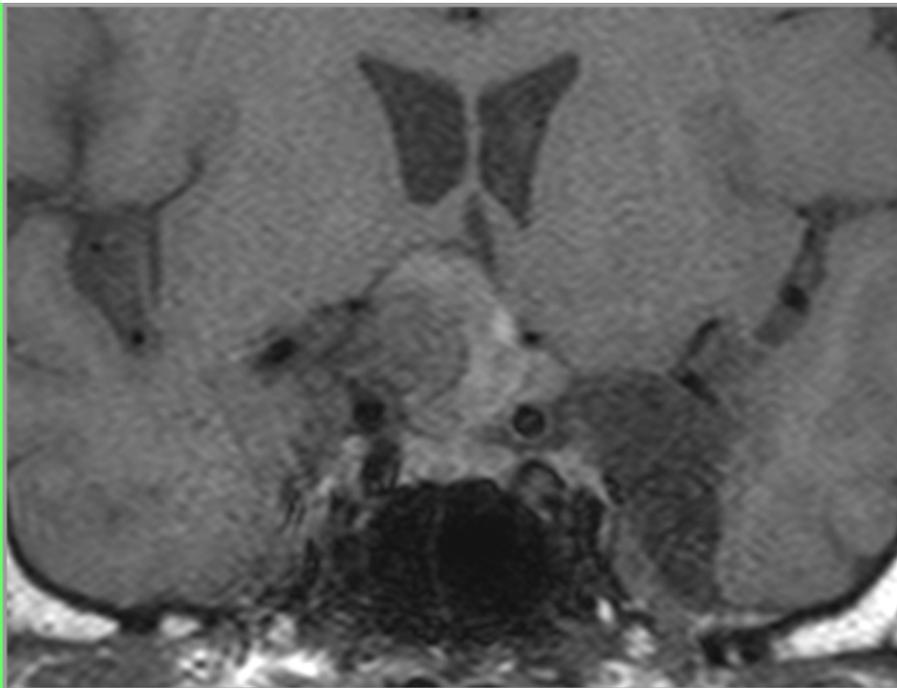

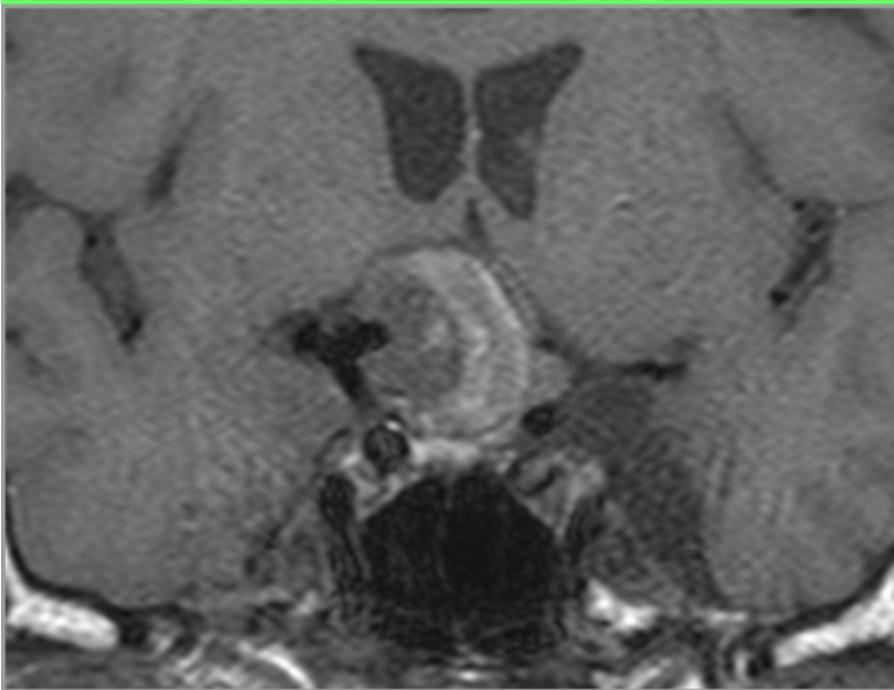

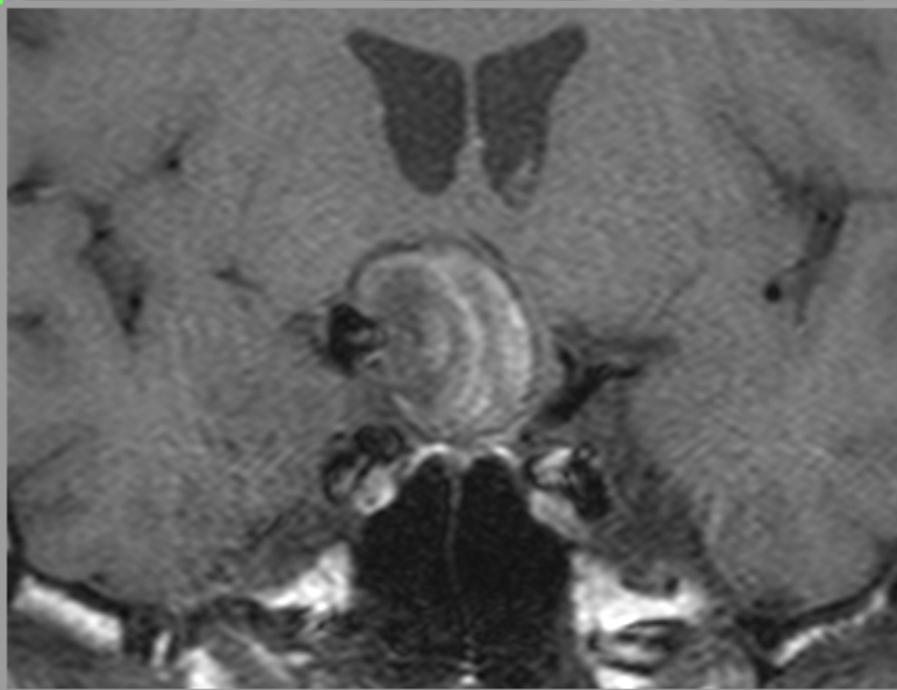

CTA

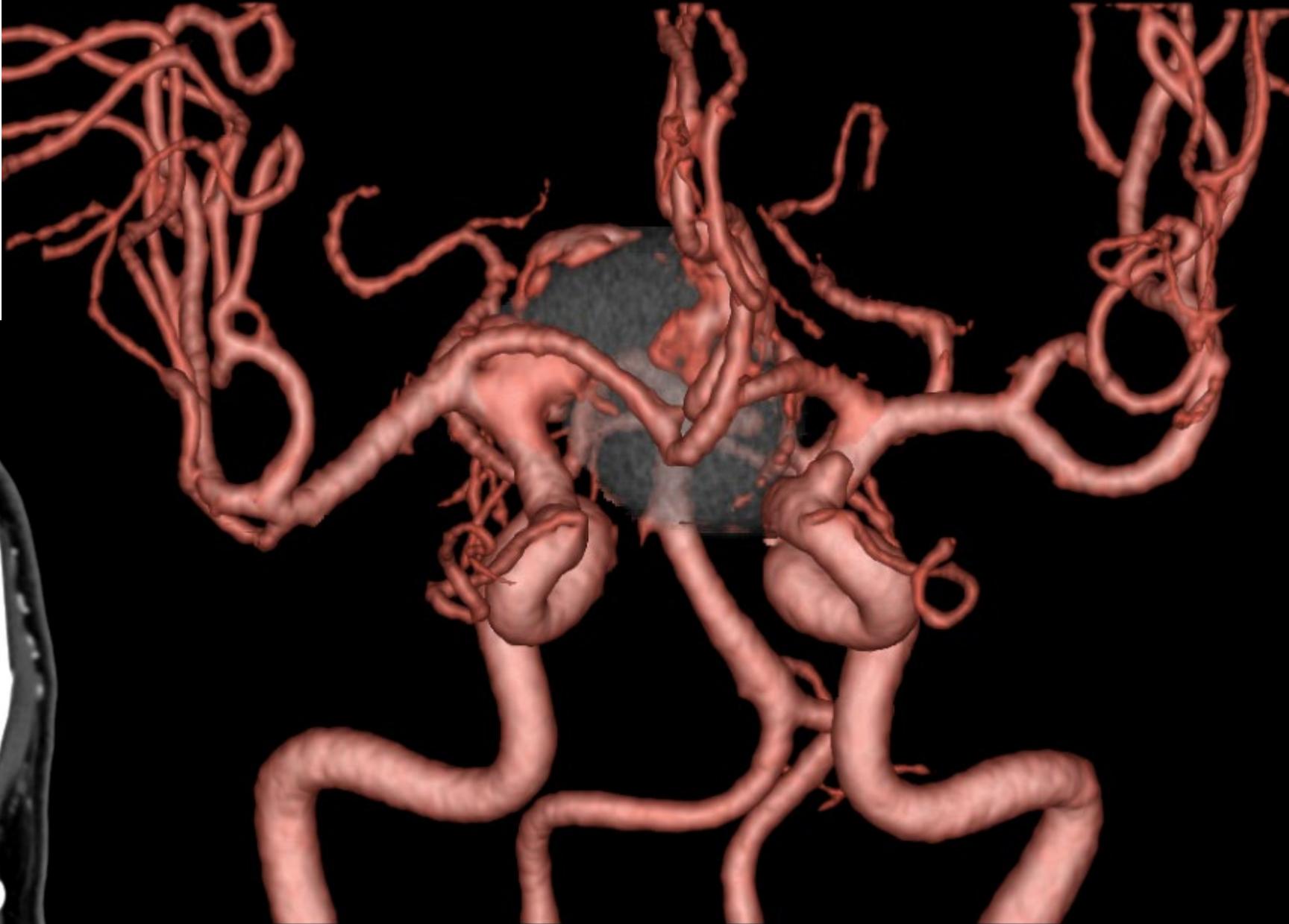

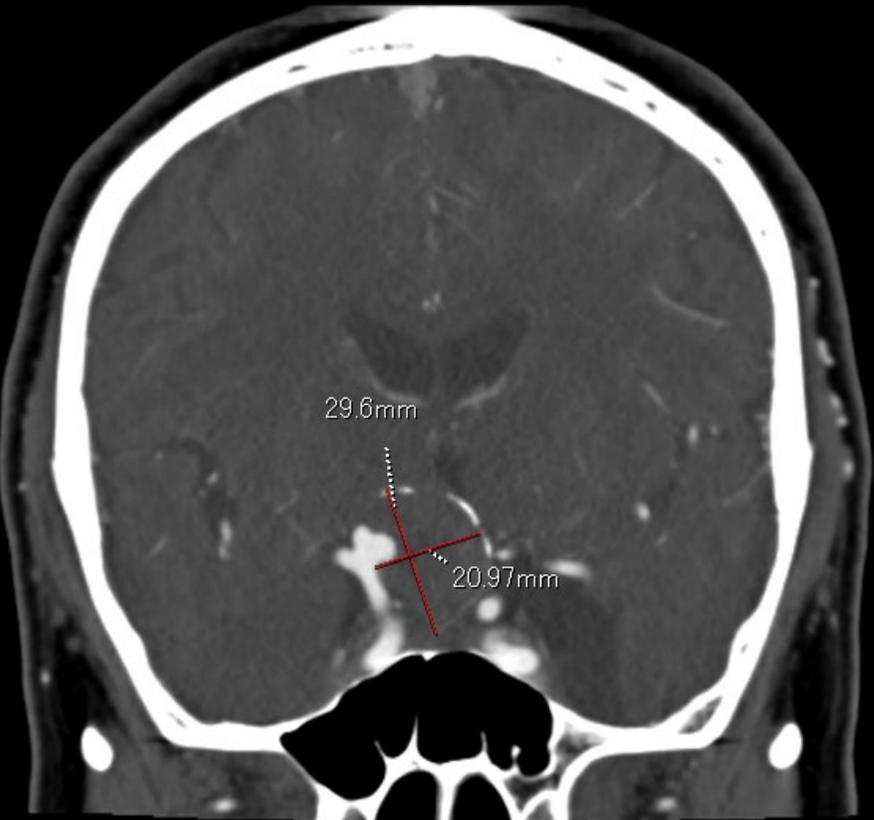

CTA

H



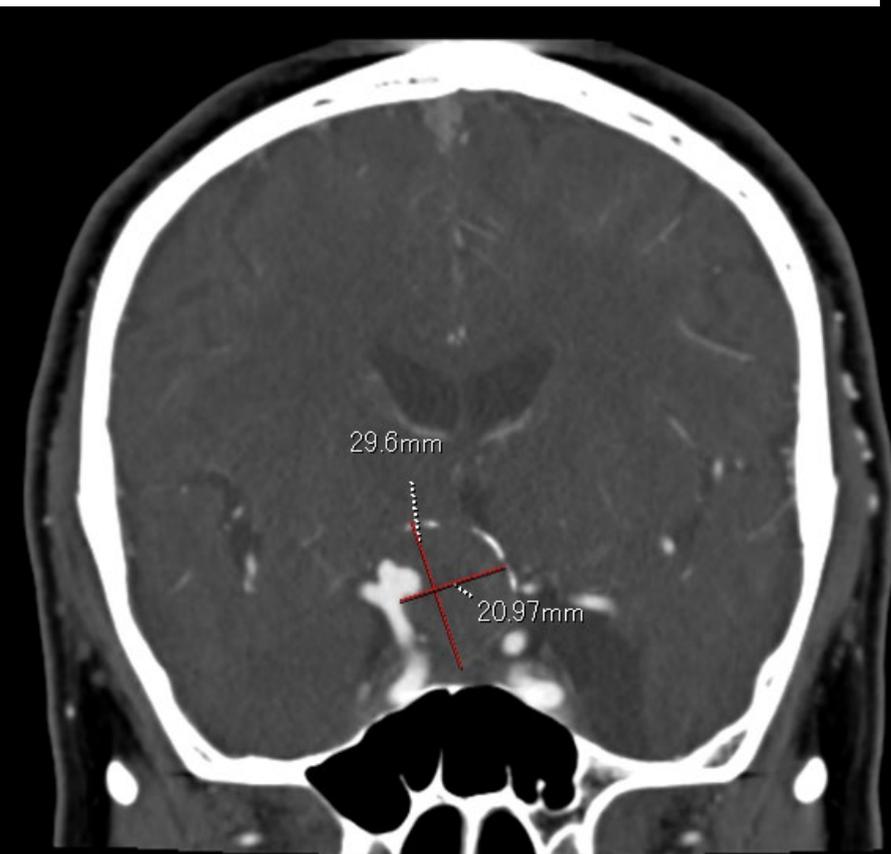

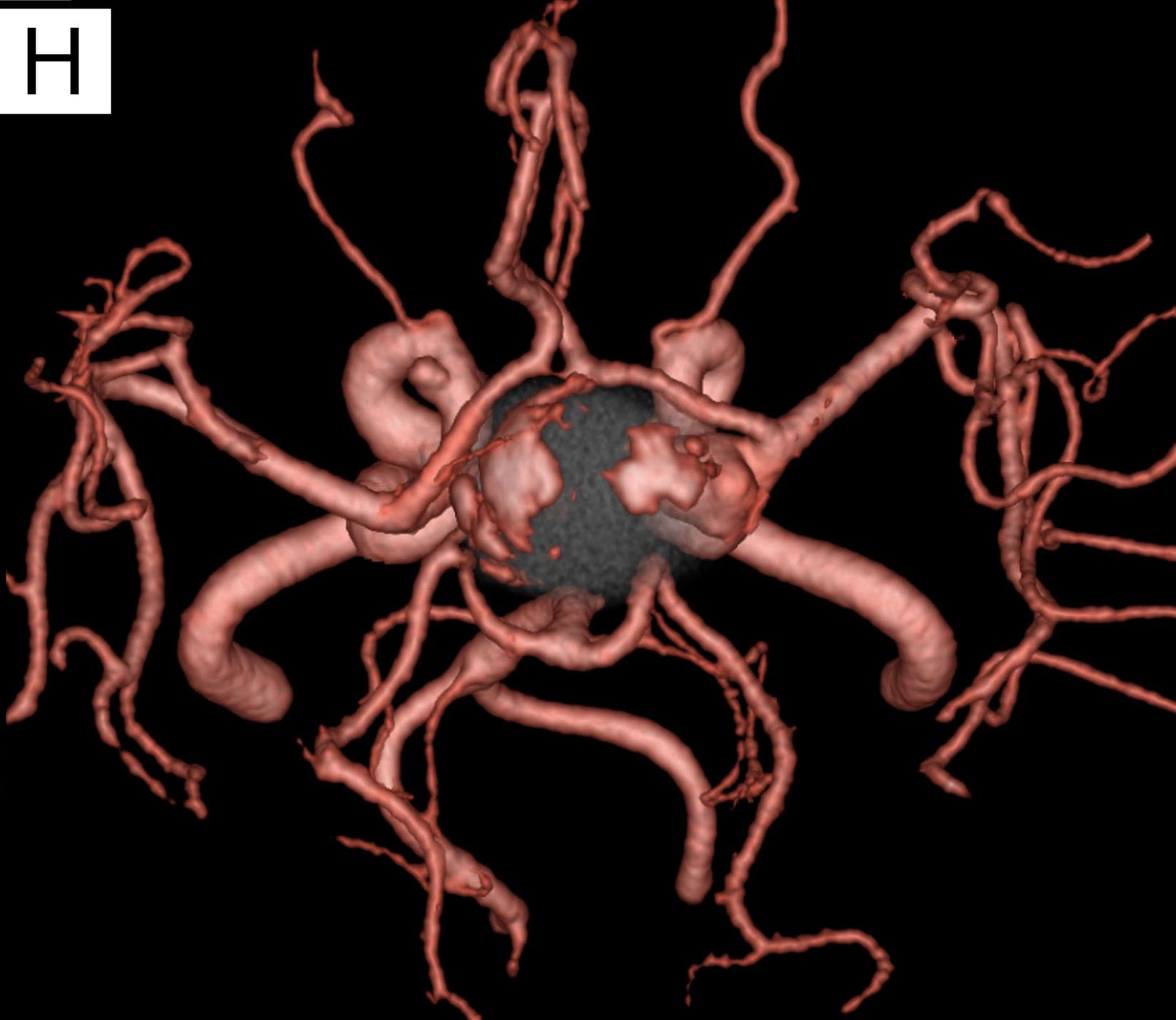

Rt. ICAG



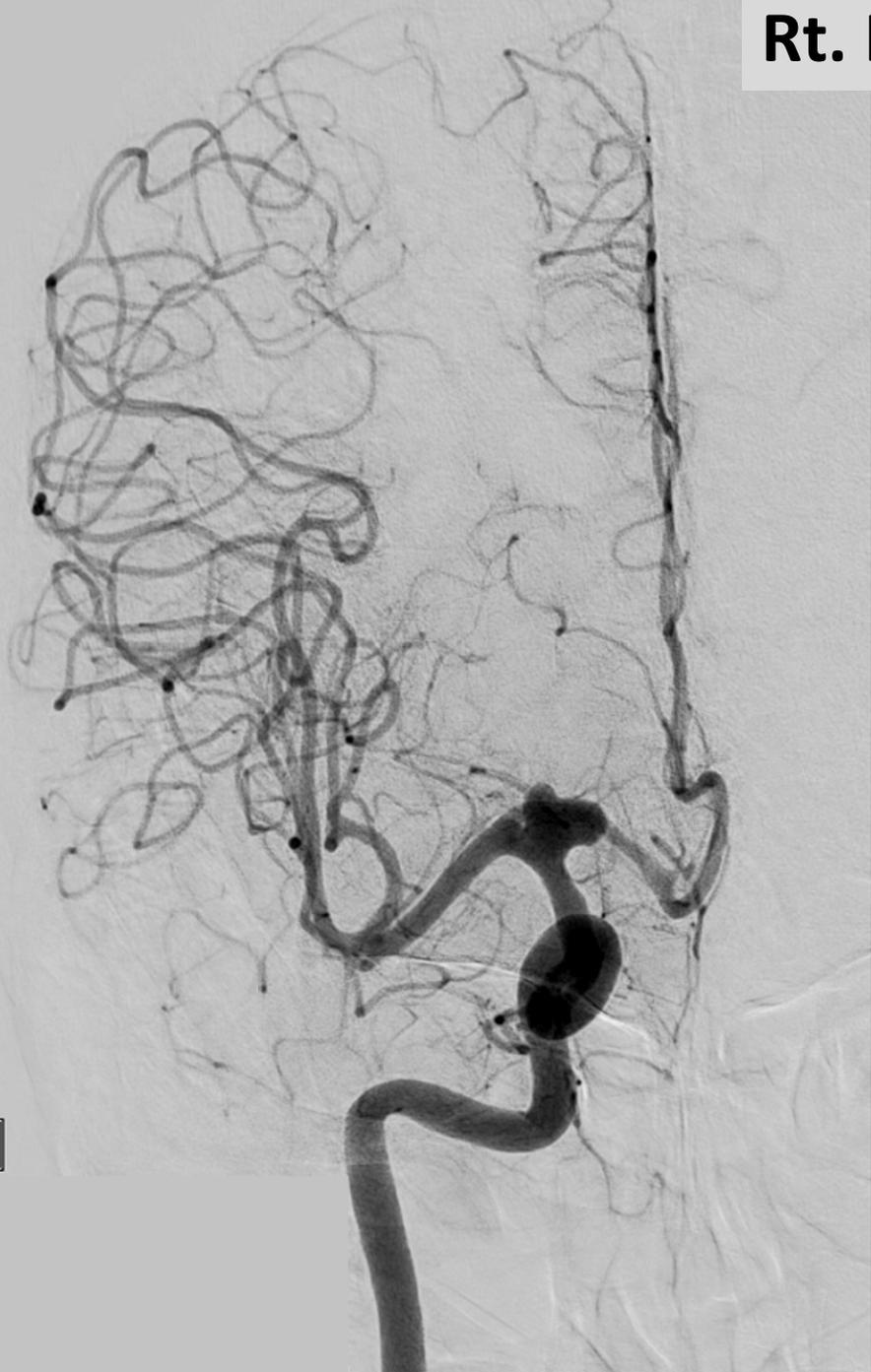

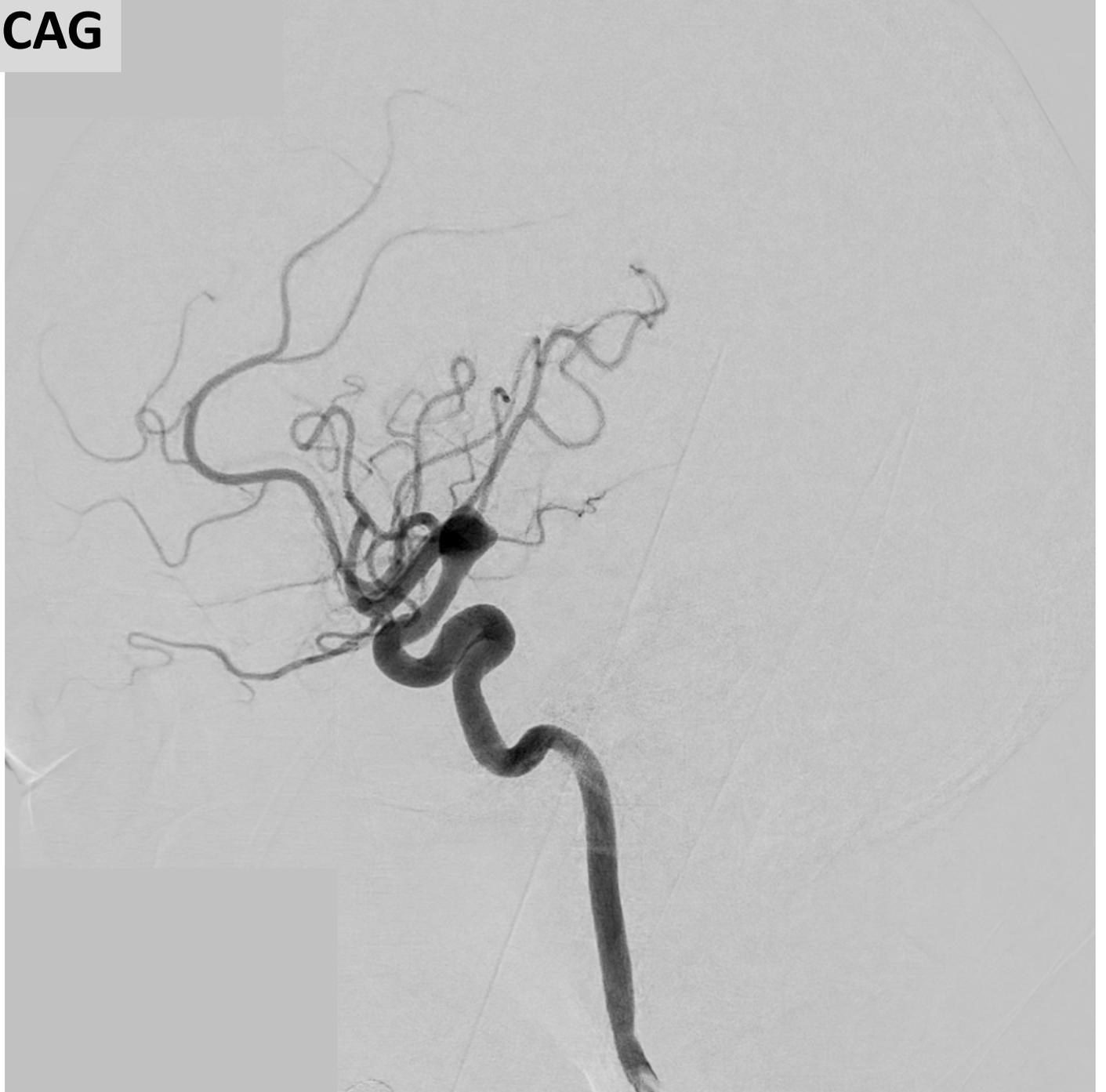

3D-RA



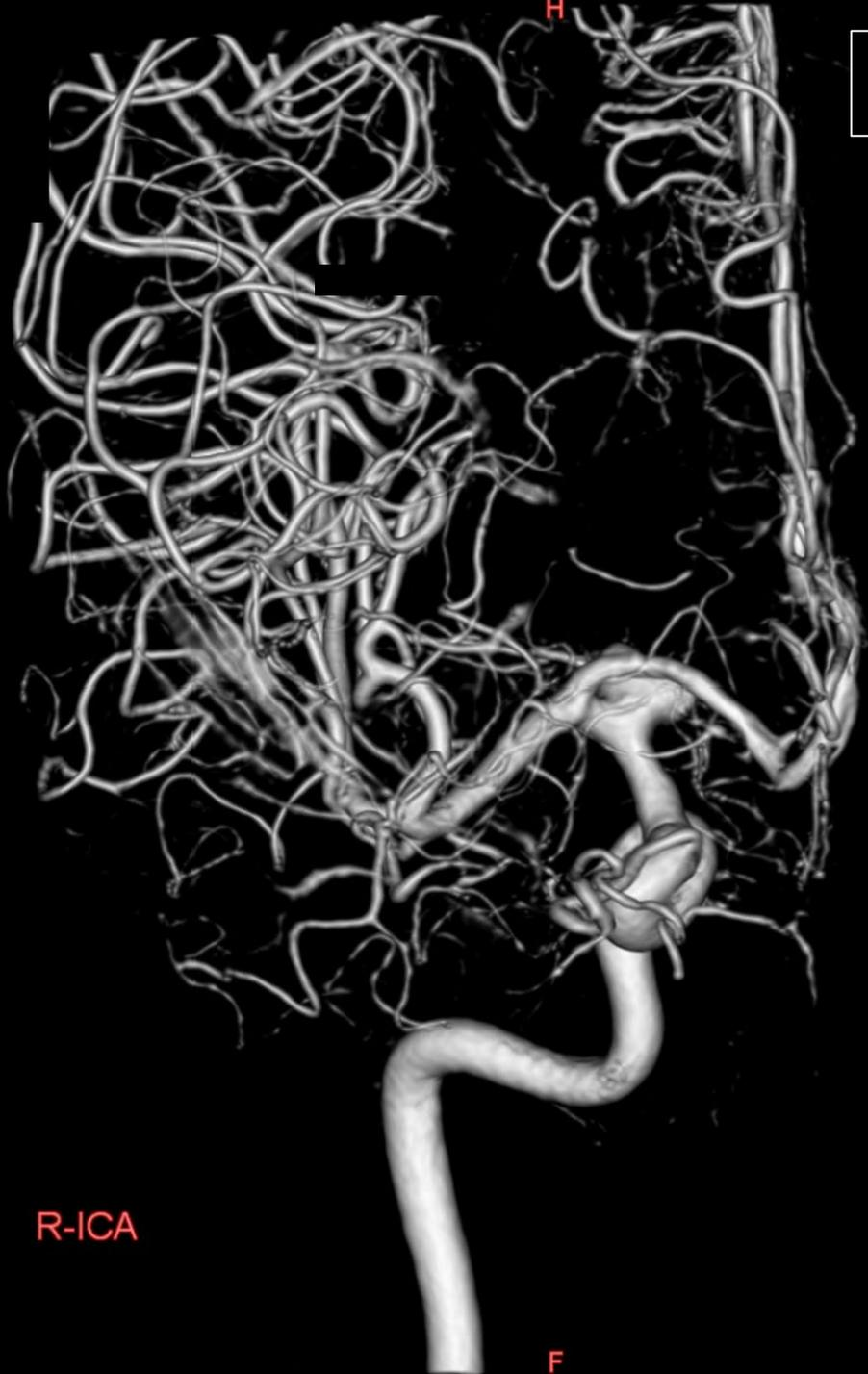

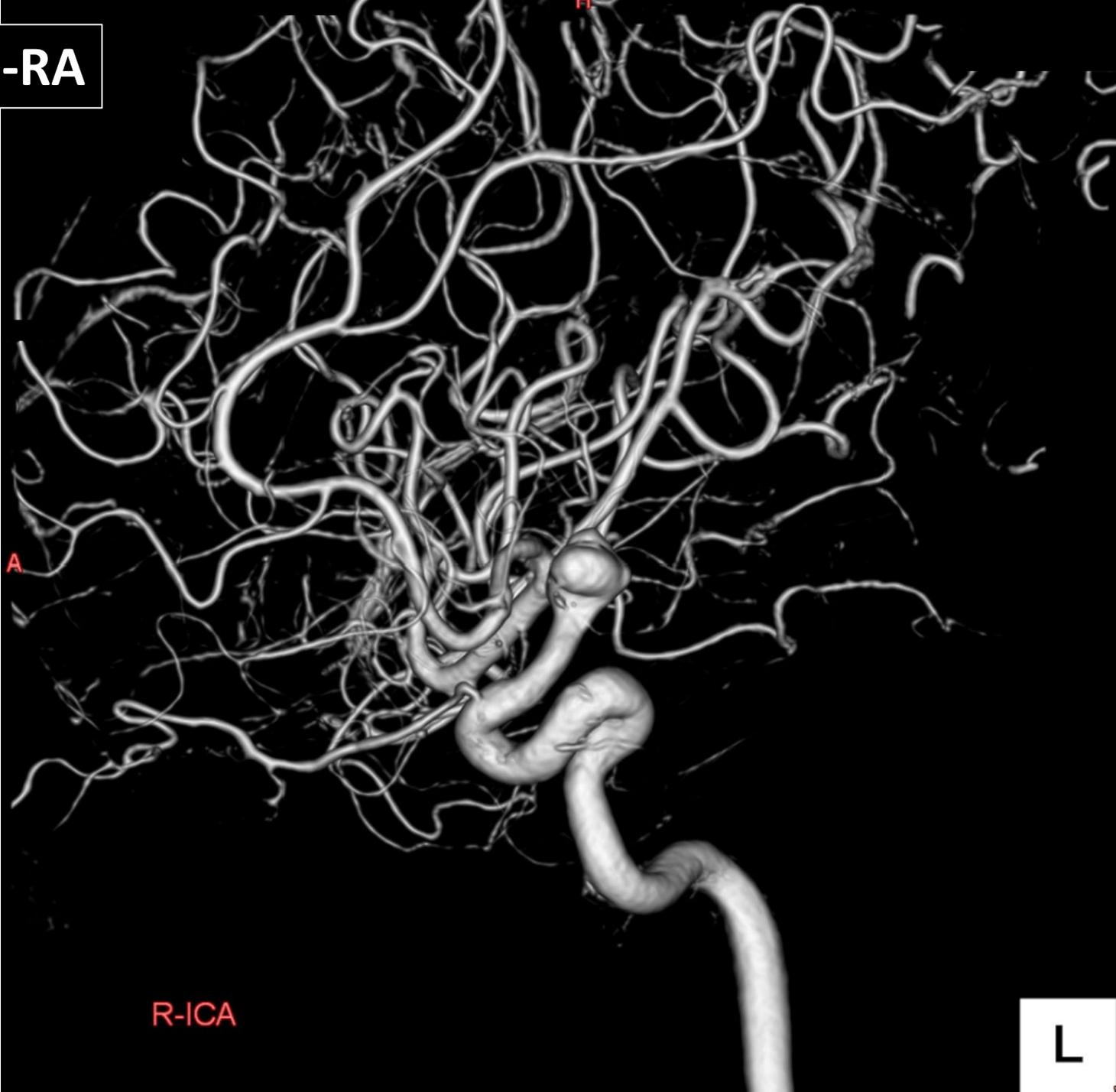

3D-RA



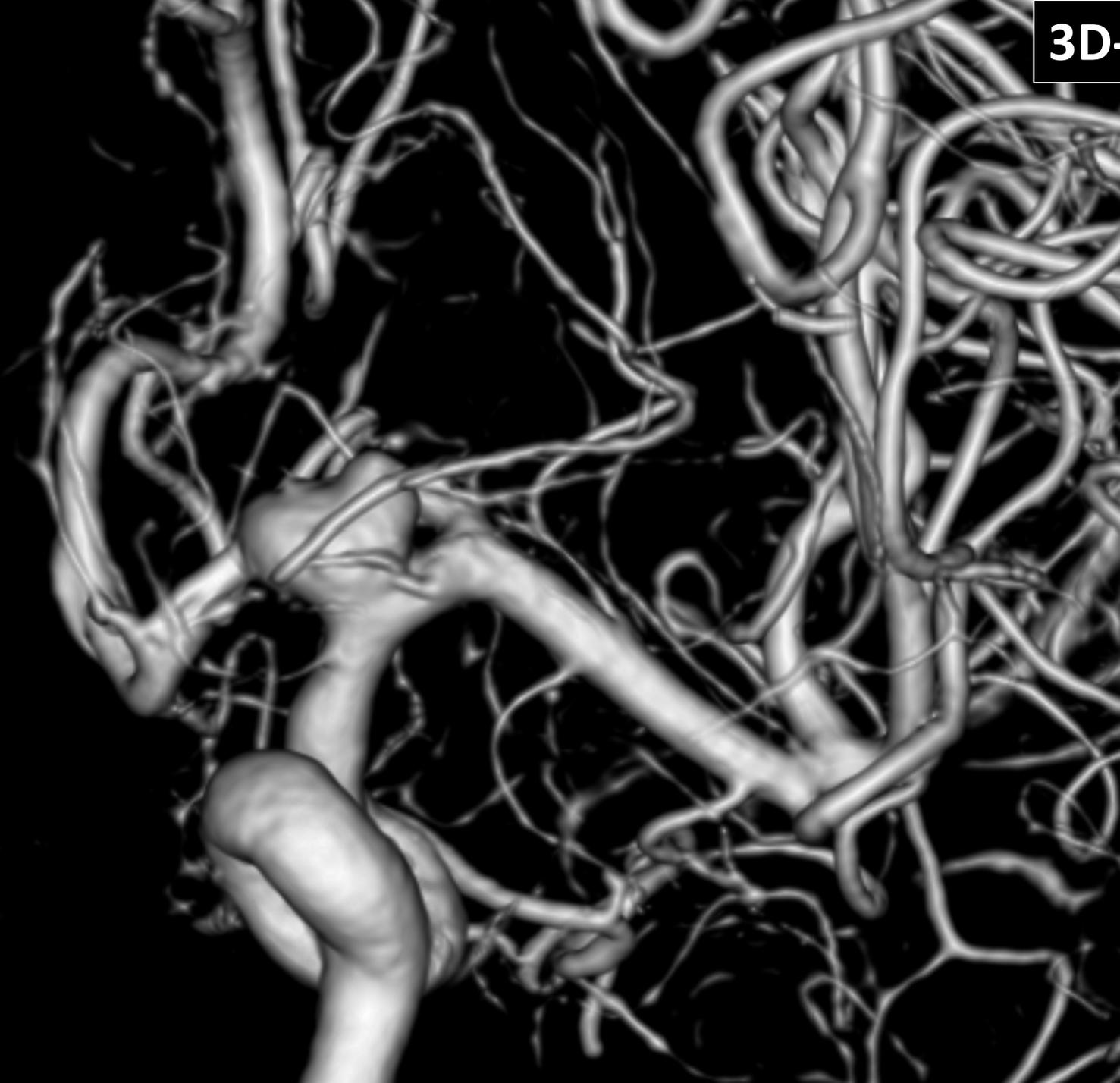

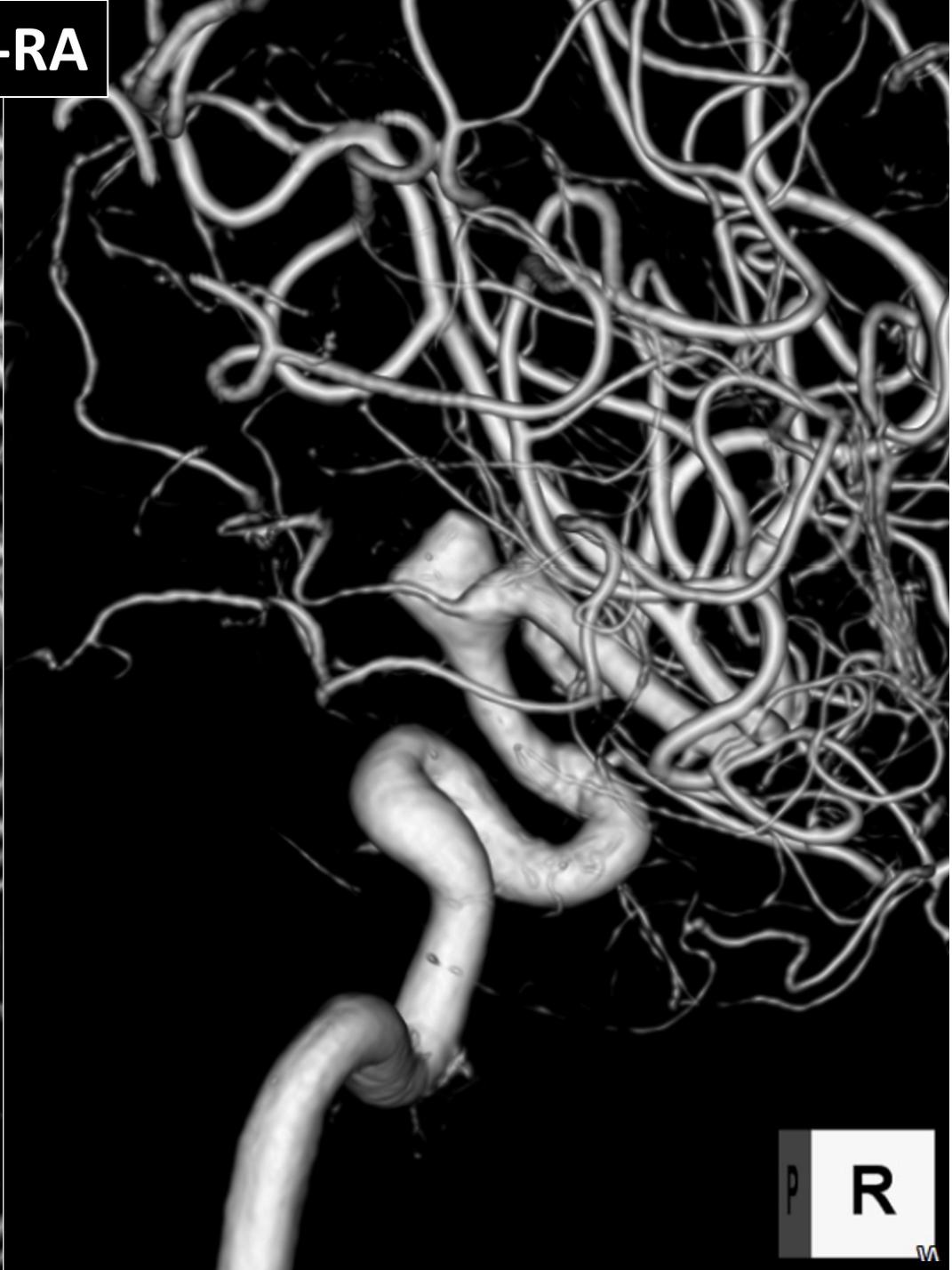

P R



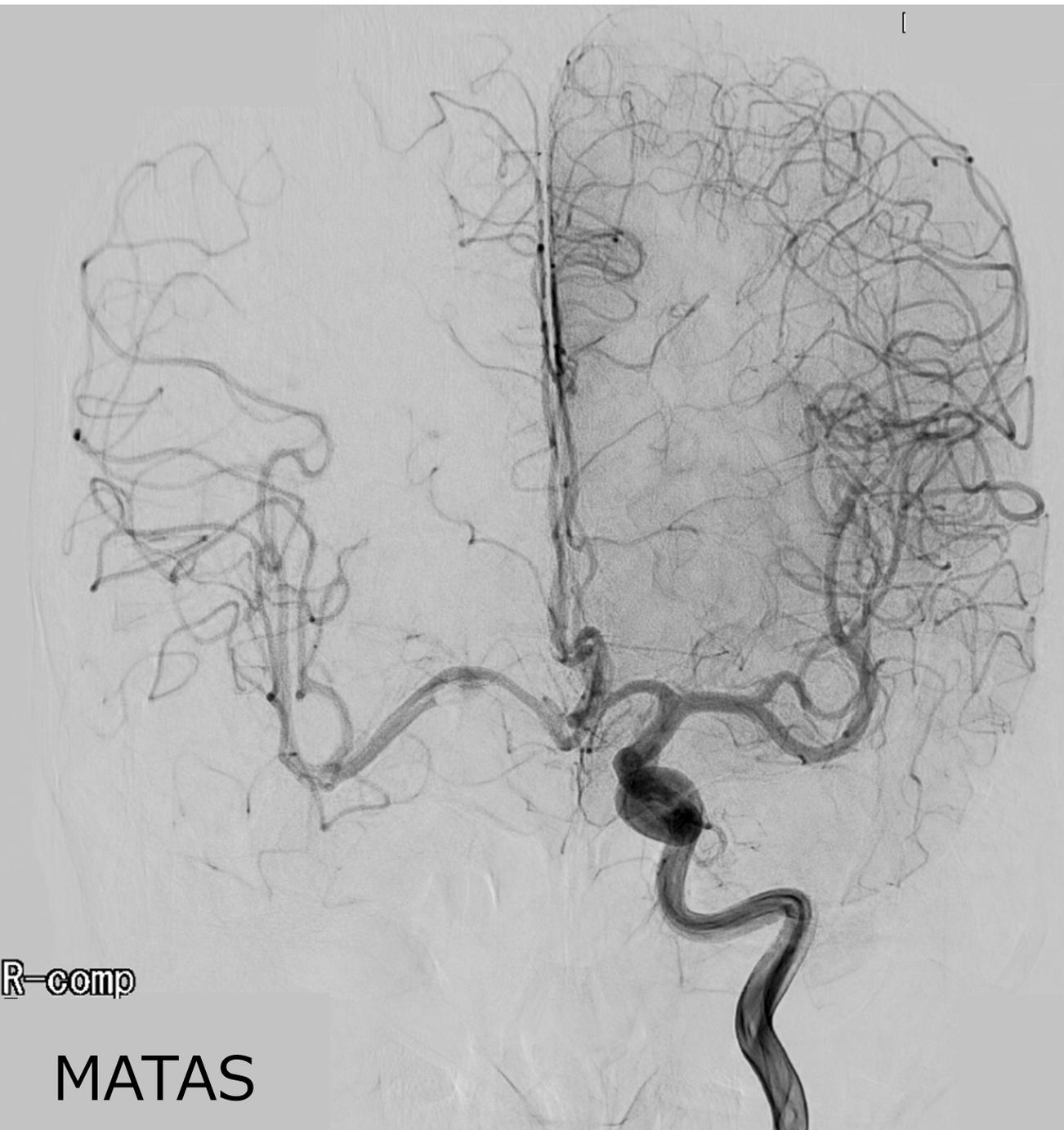

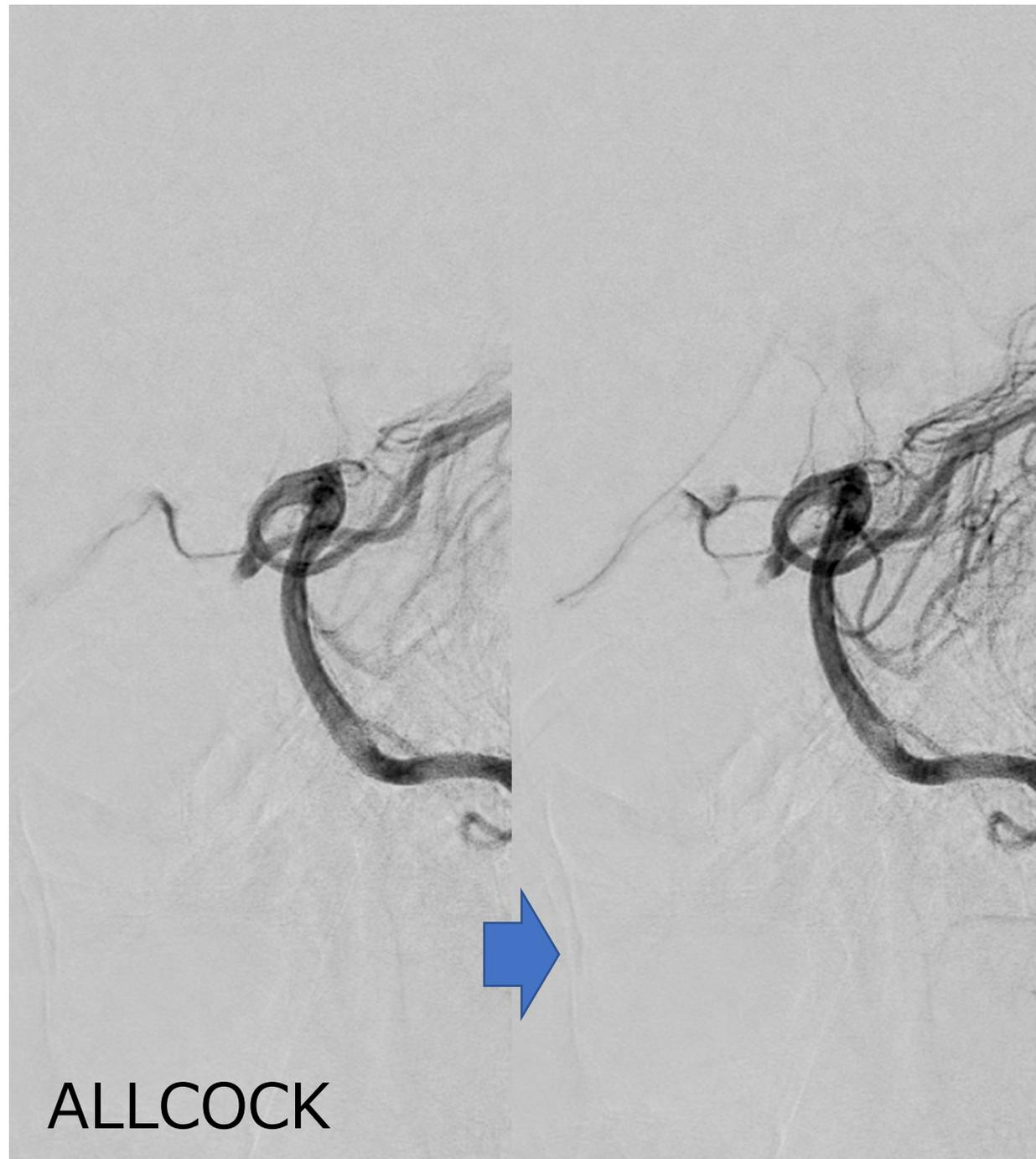

MRI Gd T1 axial



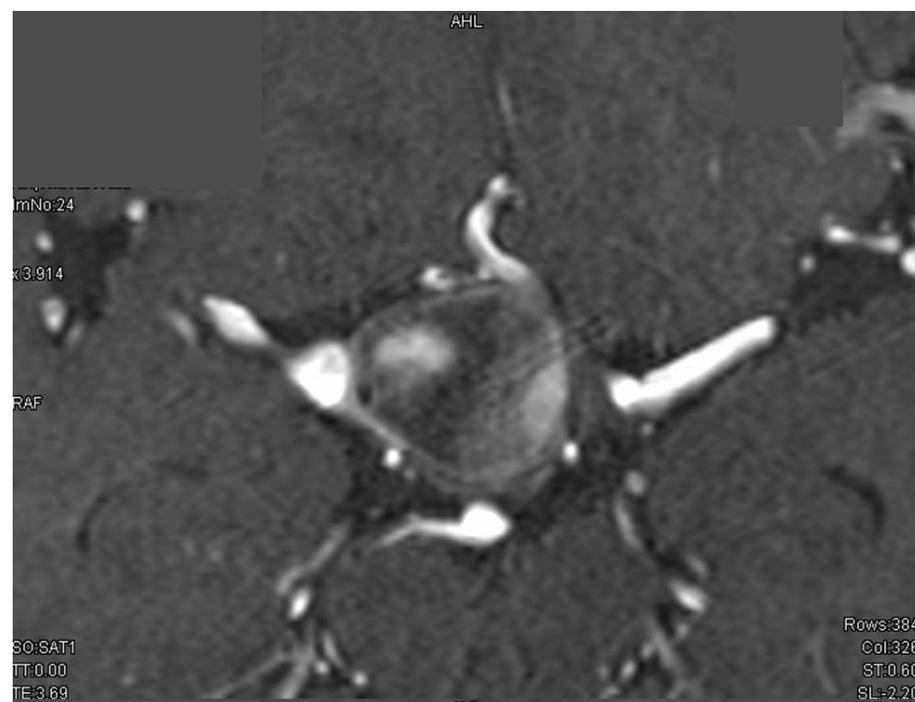

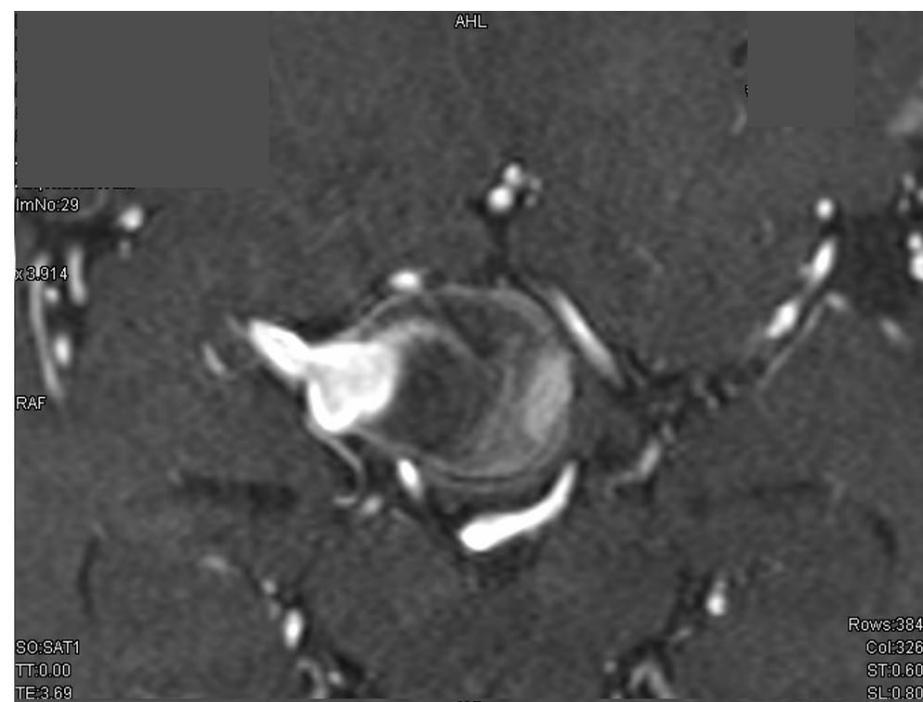

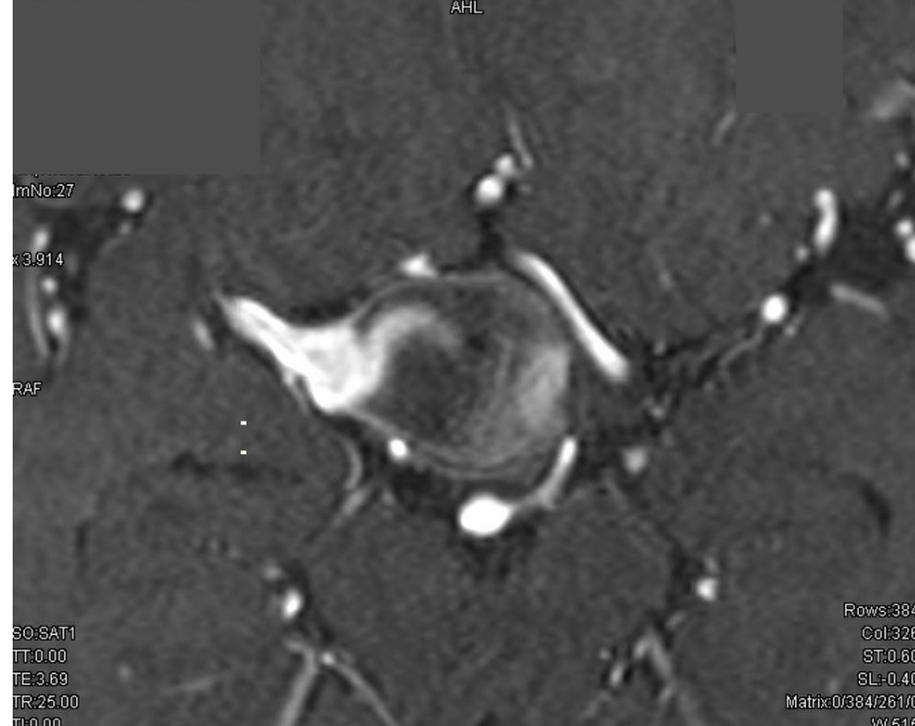

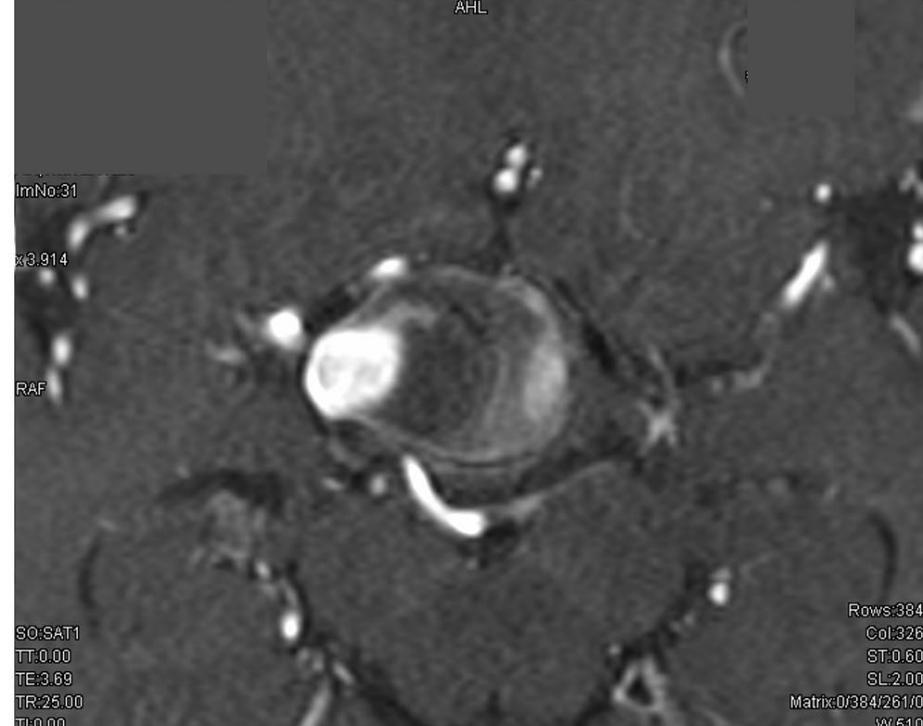

**MRI
Gd T1
coronal**



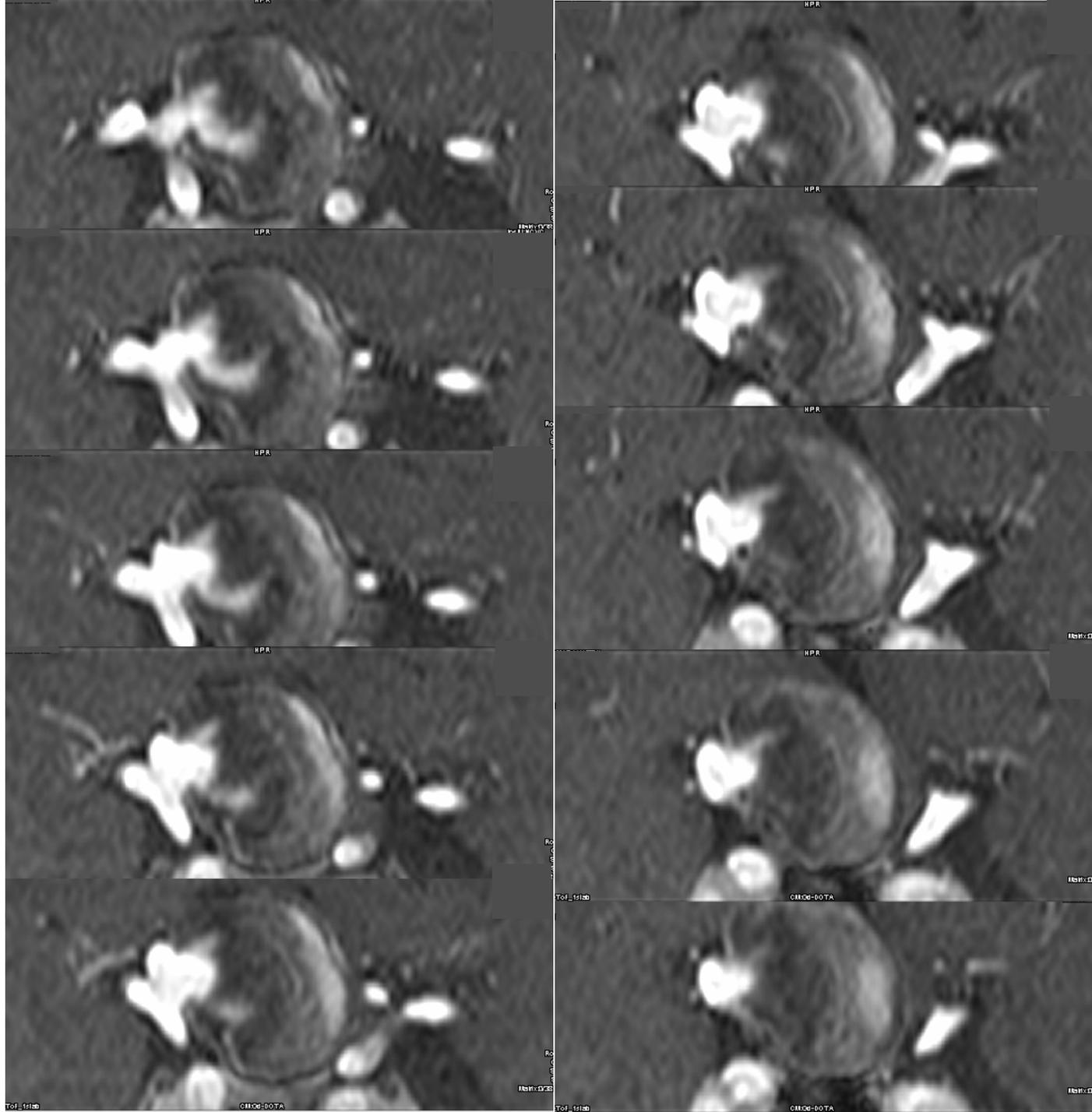

Case 3 summary

- ✓ 症候性(右視神経障害)巨大ICA動脈瘤
- ✓ 大部分が血栓化
- ✓ Pcomは細いがAllcock test (+)
- ✓ Ant choroidal a.はdistal neckの比較的近傍から起始

To be discussed...

- ✓ 治療は？ 血管内治療？ 外科手術？
- ✓ 血管内治療では、
 - ①FD ②FD+コイル ③SAC ④ その他